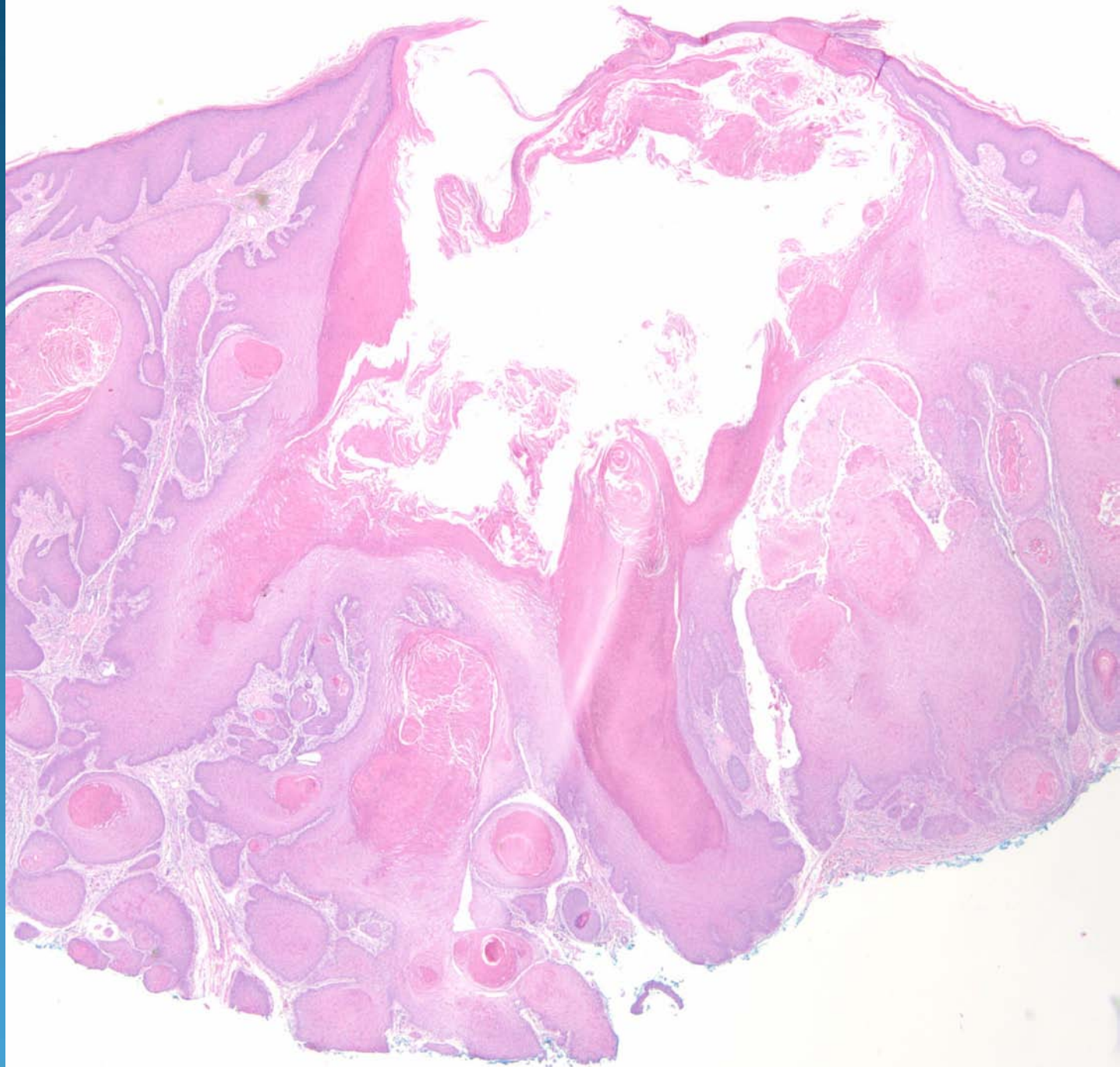
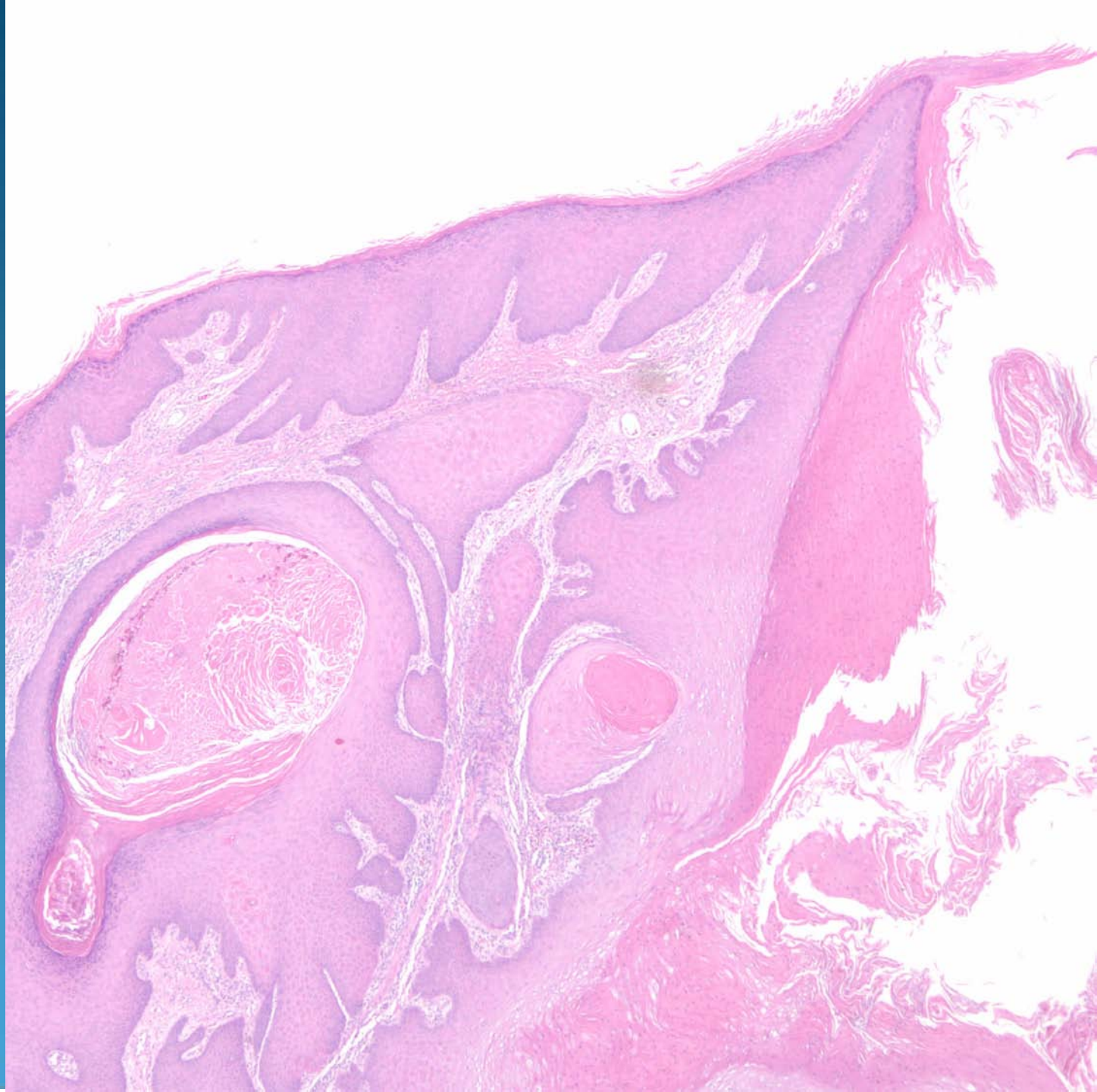
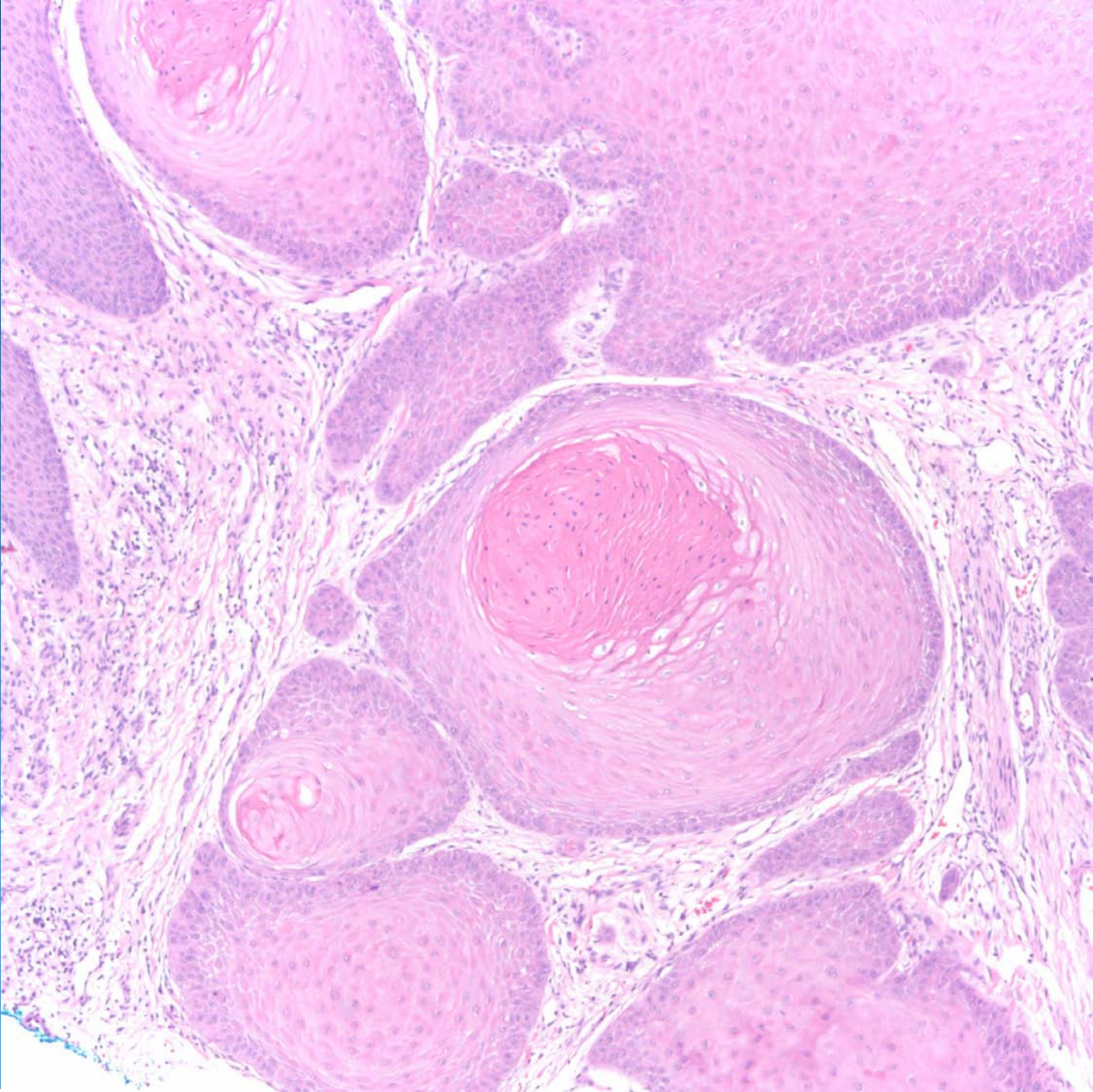
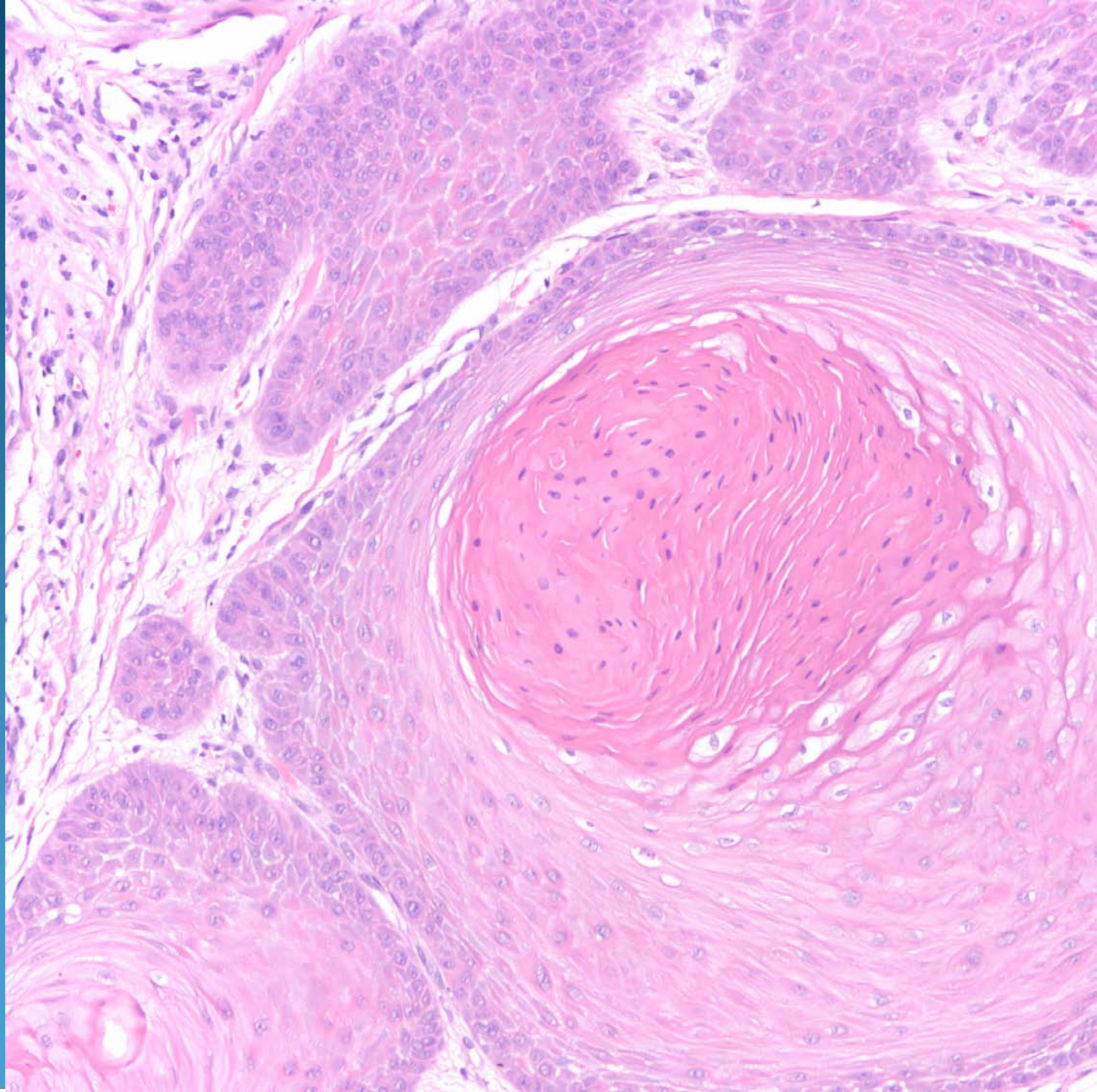
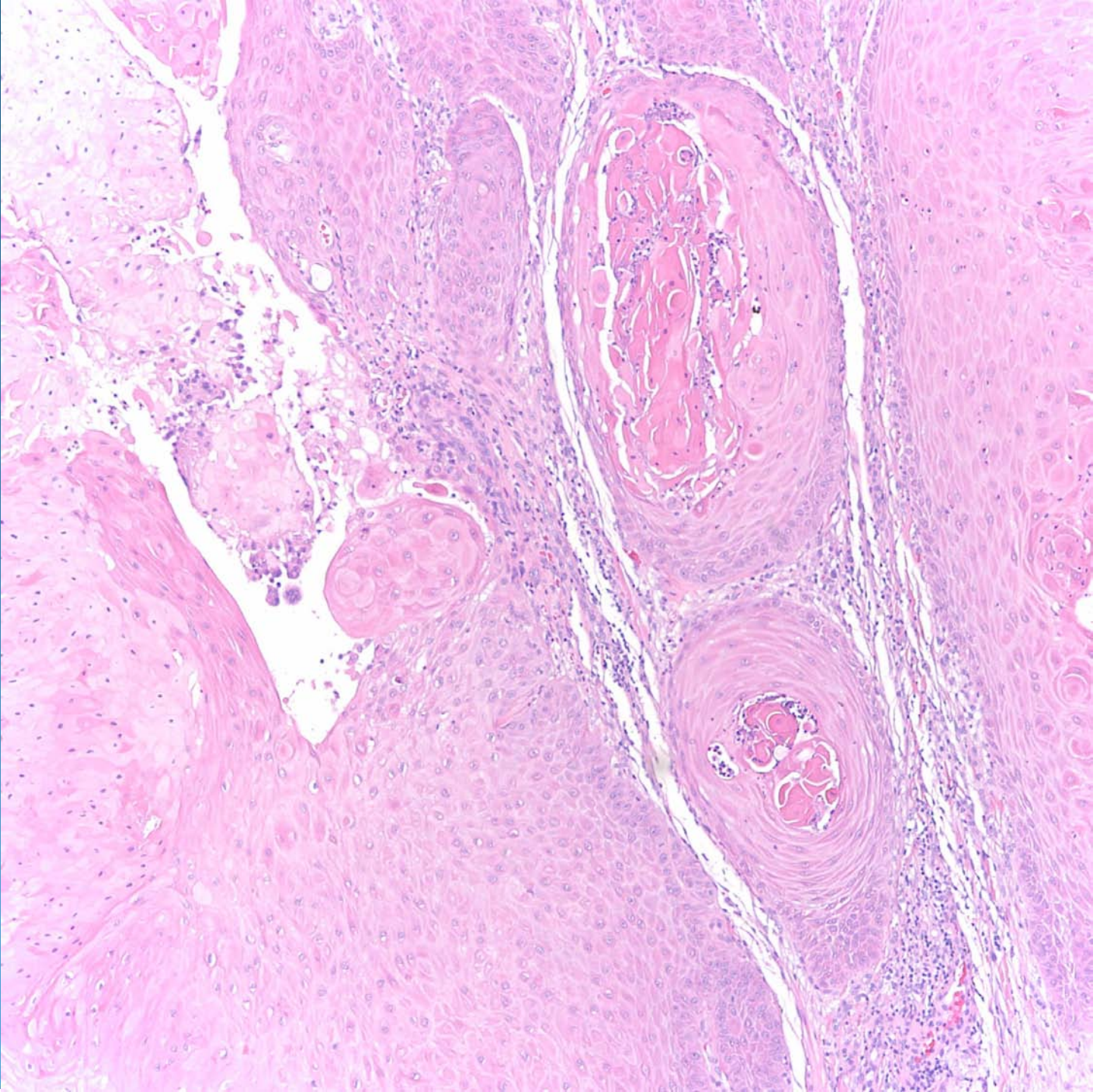


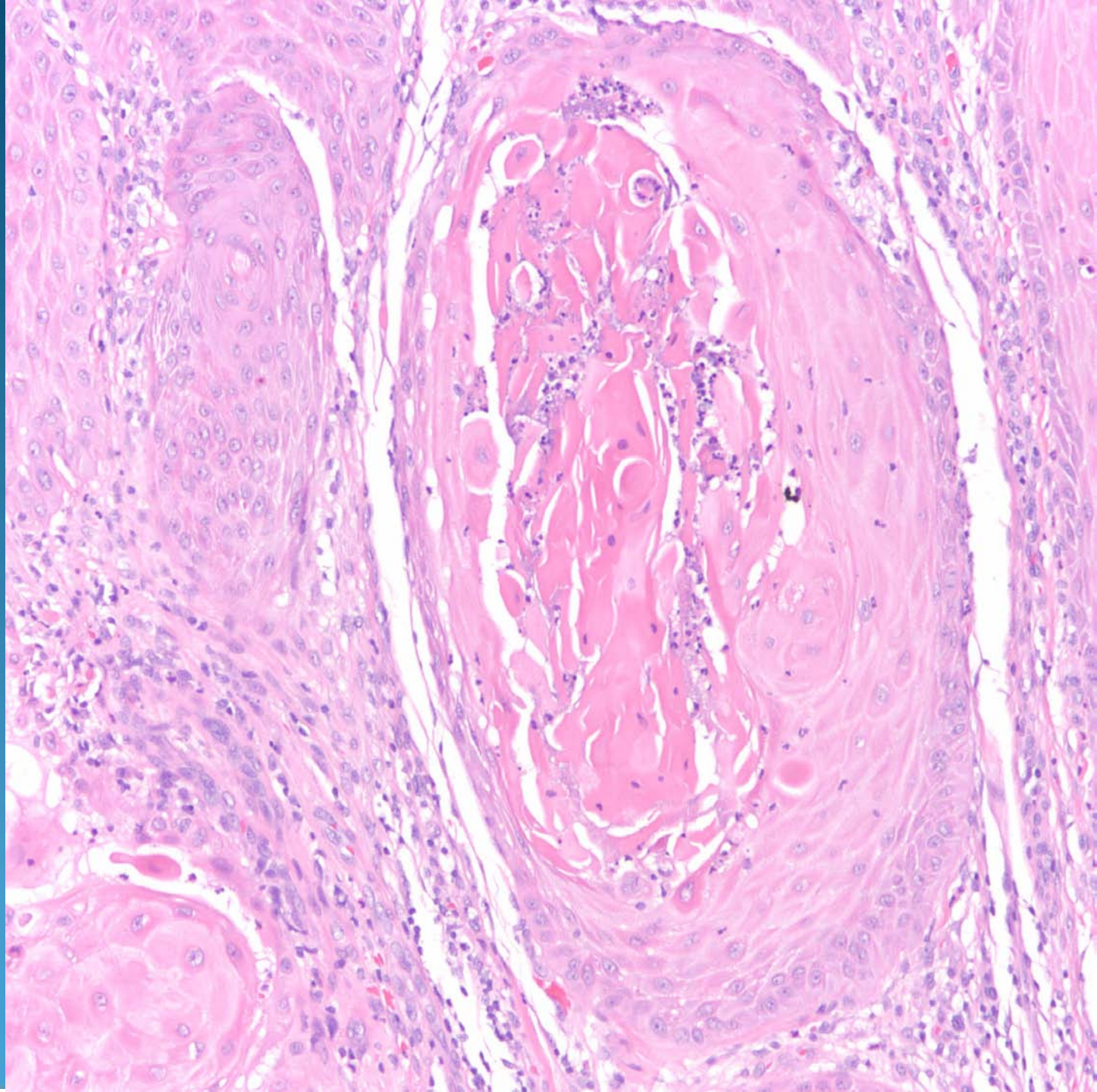


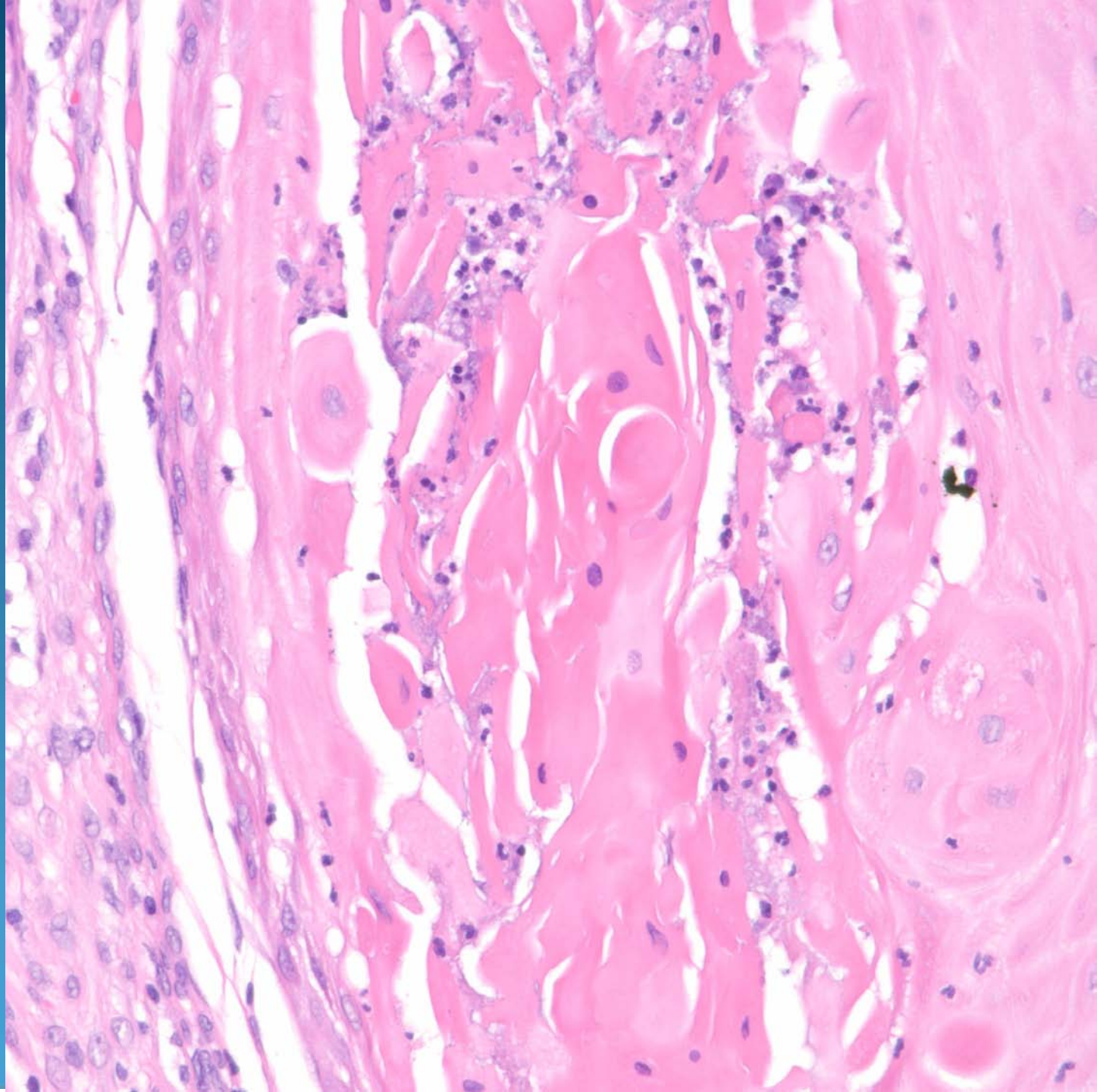










What is the best diagnosis?

- A. Basal cell carcinoma
- B. Tricholemmoma
- C. Tricholemmal carcinoma
- D. Keratoacanthoma
- E. Verruca vulgaris

Keratoacanthoma

Pearls



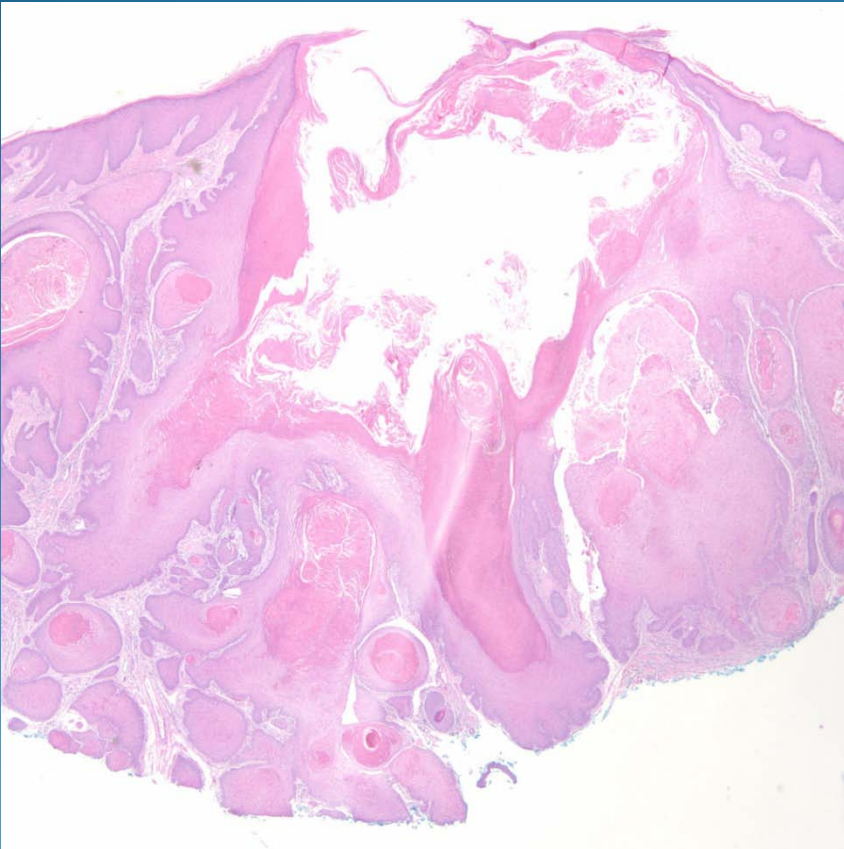

- Crateriform invagination of squamous cells with epidermal buttress
- Glassy keratinocytes with minimal pleomorphism
- May have intraepidermal neutrophils